Genou face antero interne



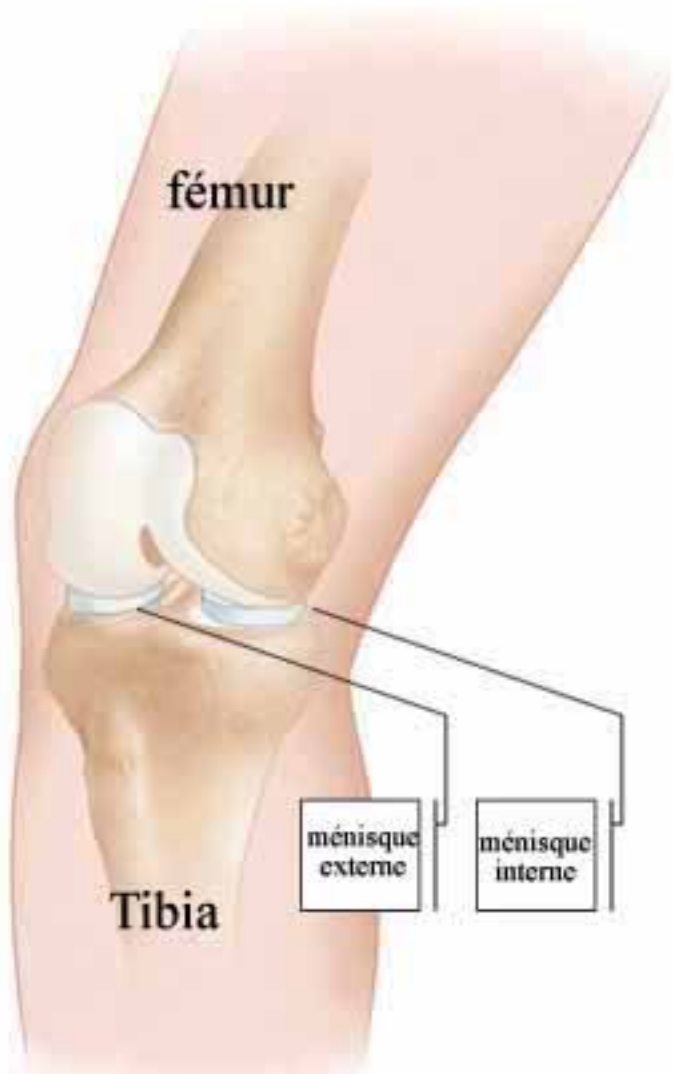

fémur

Tibia

ménisque
externe

ménisque
interne

Les ménisques



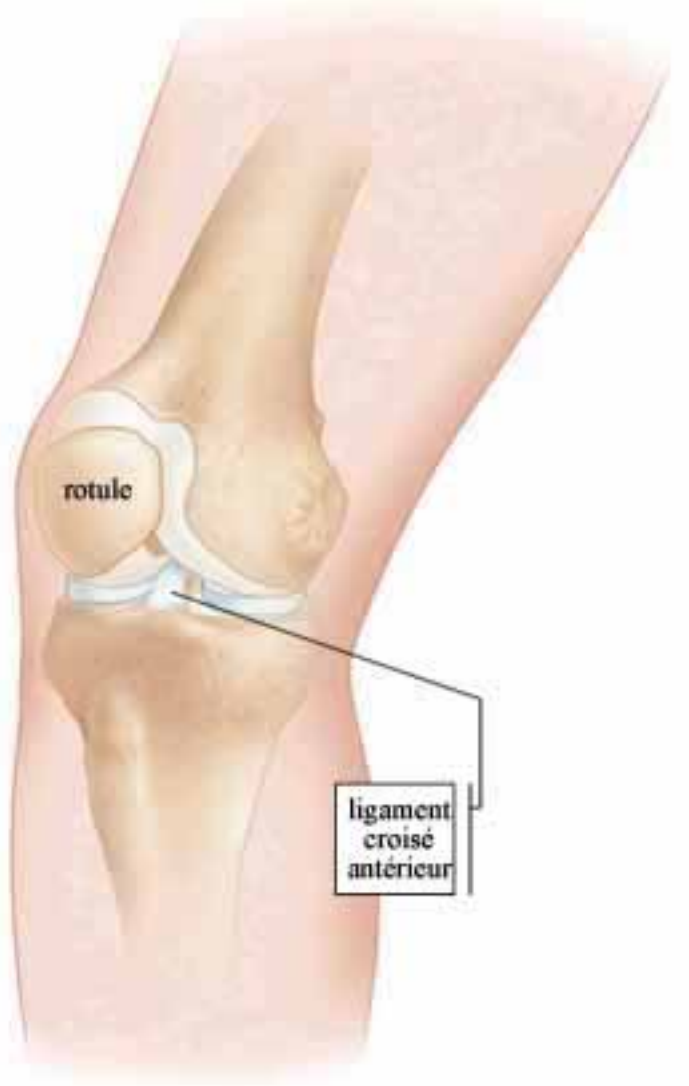

rotule

ligament
croisé
antérieur